

Lower Molar RCT CASE SUMMARY: 241119381285

Patient Mr. Venkatesan presented with irreversible pulpitis in relation to 46. Endodontic treatment was performed, during which long, curved canals were carefully negotiated, cleaned, shaped, disinfected, and obturated. Owing to the extent of coronal tooth loss, a bonded endocrown was subsequently fabricated and adhesively cemented as the definitive restoration.

PATIENT WITH CLINICIAN



OCCLUSAL MAXILLA



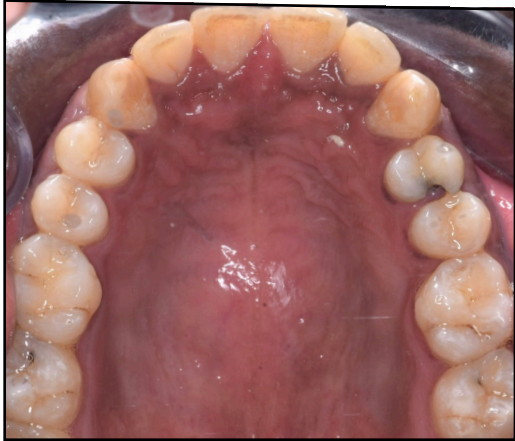

OCCLUSAL MANDIBLE



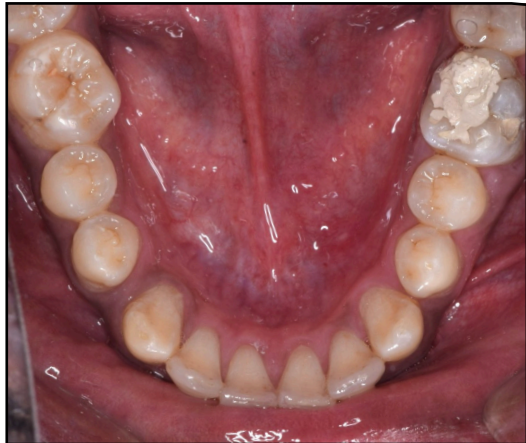

INTRAORAL FRONTAL



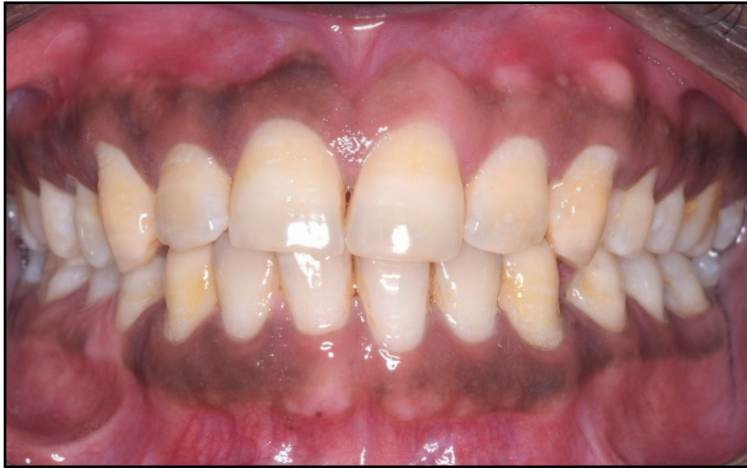

INTRAORAL RIGHT SIDE



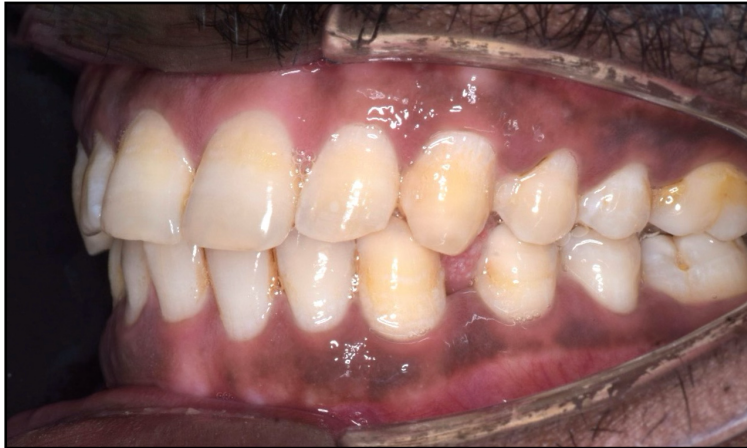

INTRAORAL LEFT SIDE



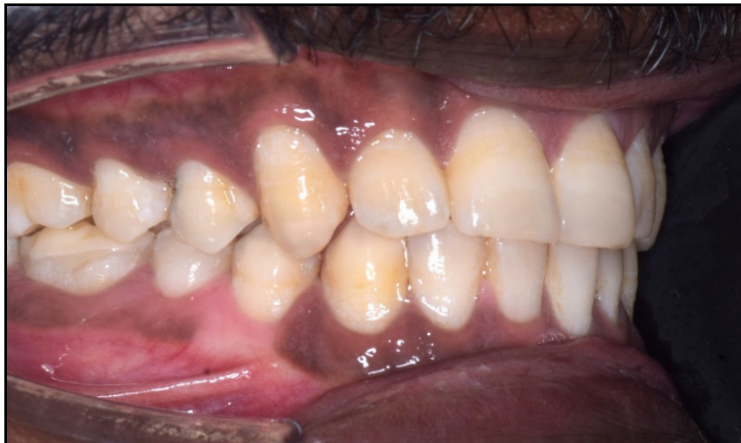

PRE-OPERATIVE



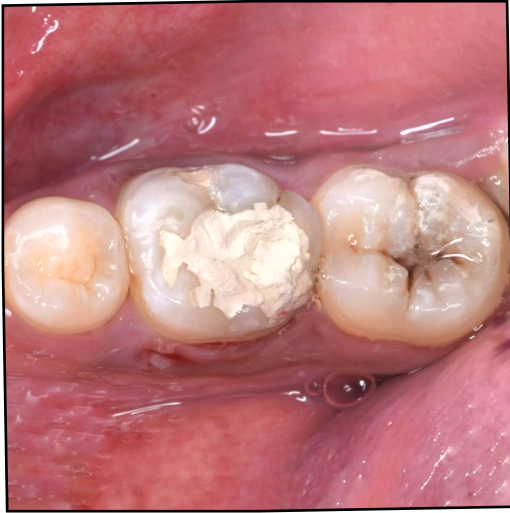

PREOPERATIVE X- RAY



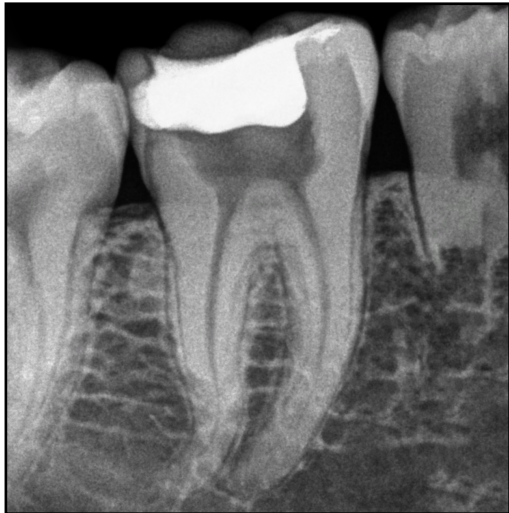

ACCESS CAVITY



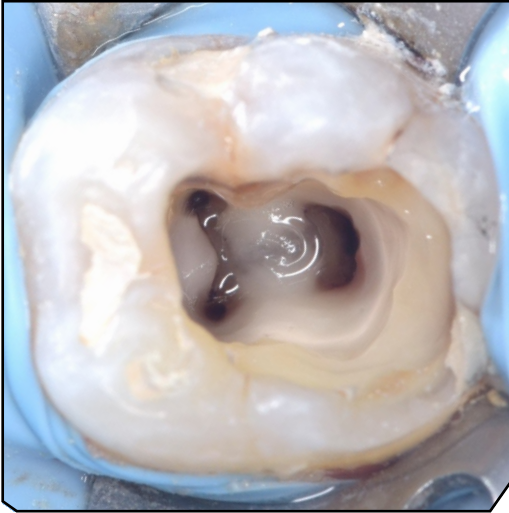

WORKING LENGTH



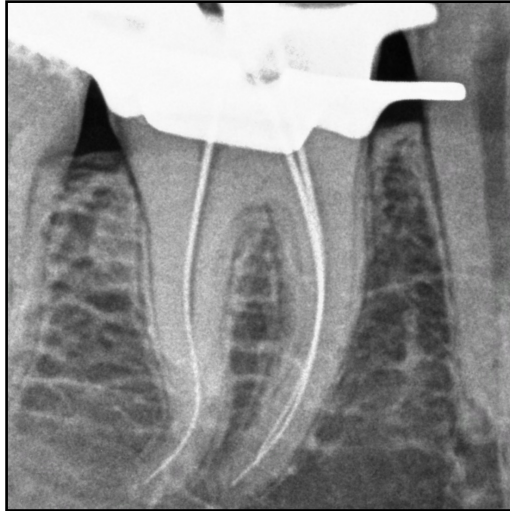

MASTER CONE



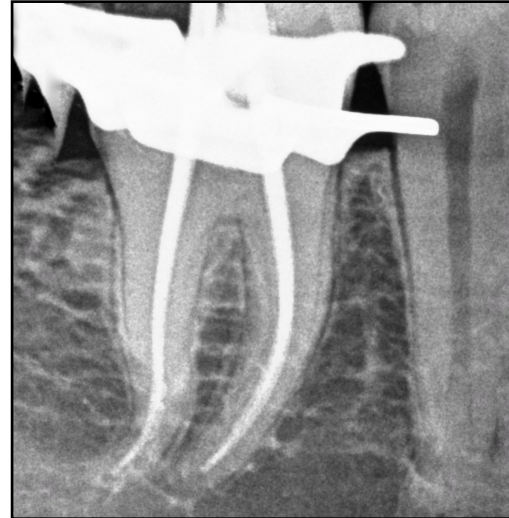

OBTURATION



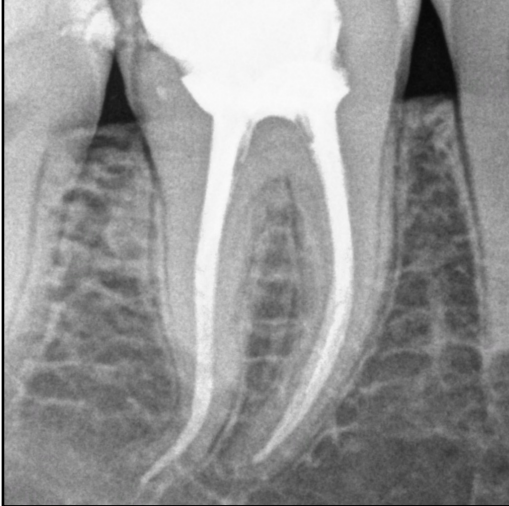

CROWN PREP



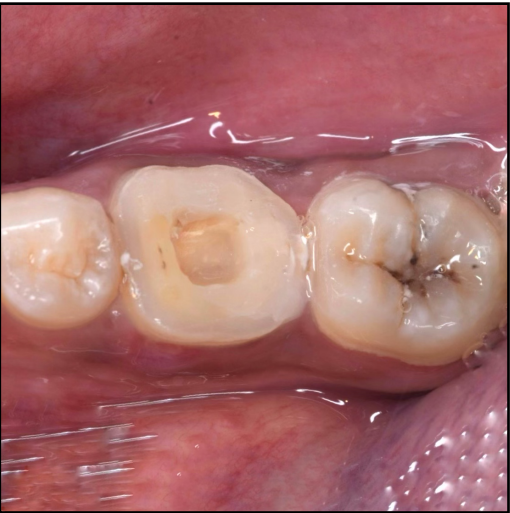

POST OPERATIVE



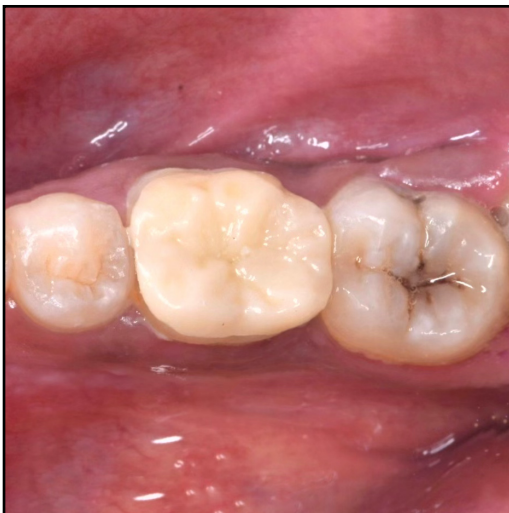

POST- OPERATIVE X-RAY



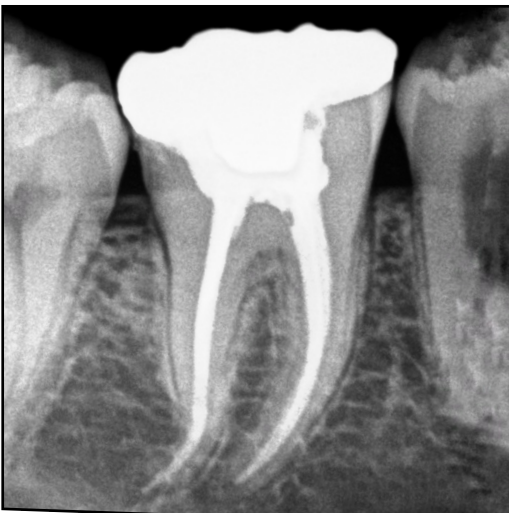

COMMENTS:

STAFF SIGN: