

PULP CAPPING CASE SUMMARY: 241028377152

Patient Ms. Niveda reported with caries in 36. On radiographic examination, carious lesion approximating the pulp was noted. On sensibility testing tooth showed signs of reversible pulpitis. Caries excavation was done using slow speed bur under strict isolation. Pulp capping was done using MTA followed by placement of RMGIC base. Permanent restoration was given.

PATIENT WITH CLINICIAN



OCCLUSAL MAXILLA



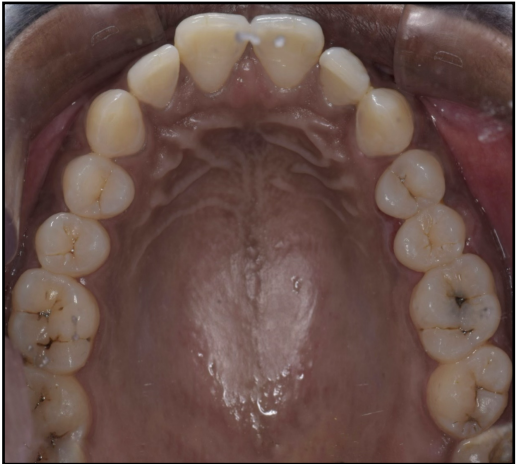

OCCLUSAL MANDIBLE



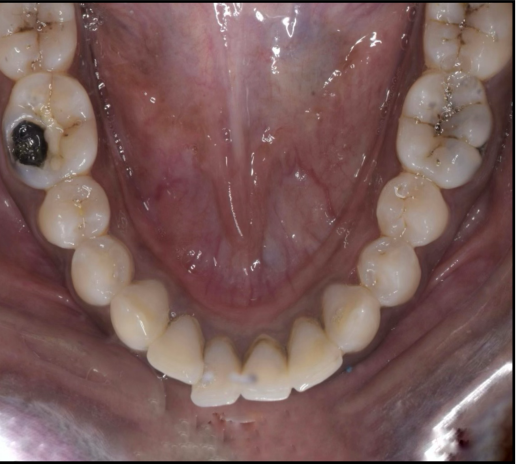

INTRAORAL FRONTAL



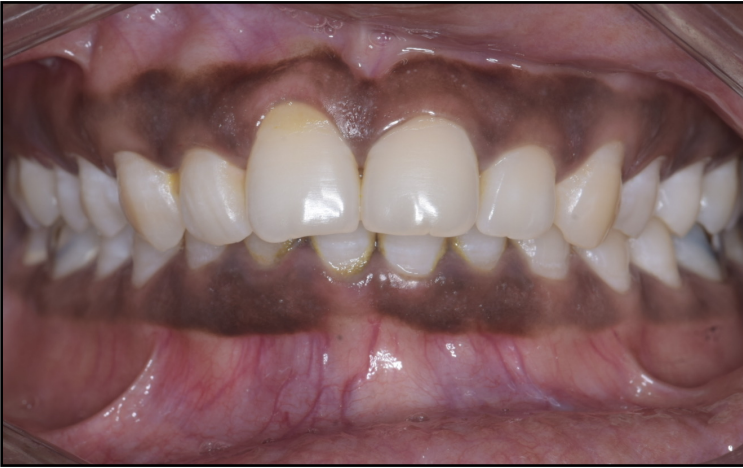

INTRAORAL RIGHT SIDE



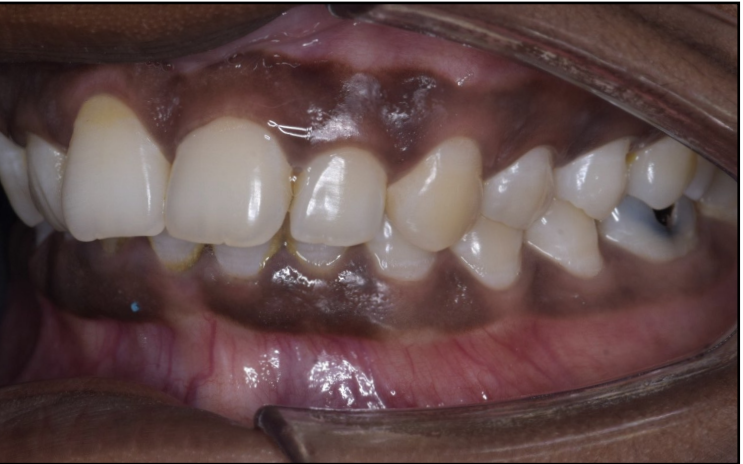

INTRAORAL LEFT SIDE



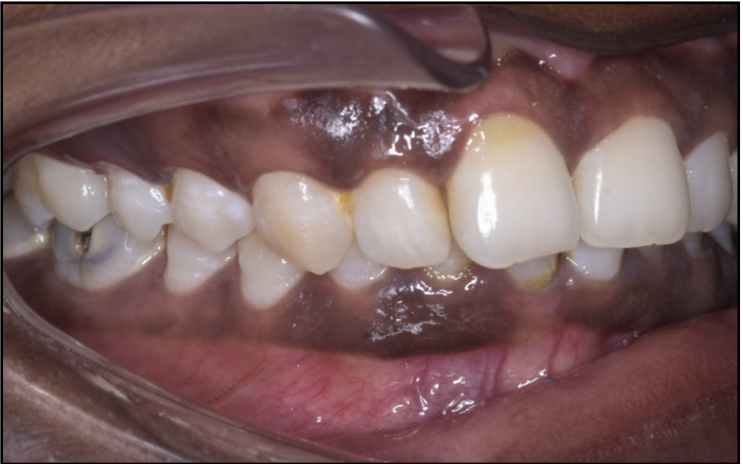

PRE-OPERATIVE



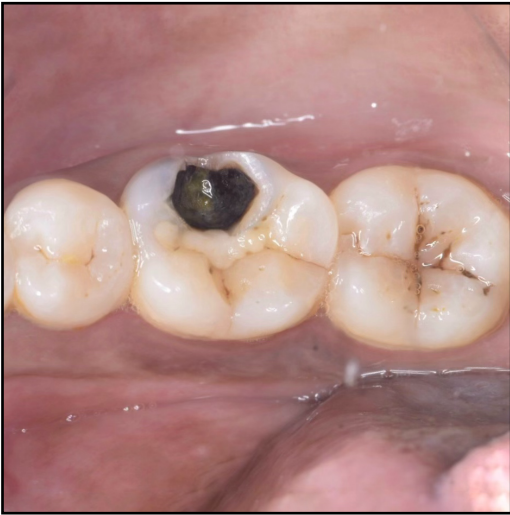

PREOPERATIVE X- RAY



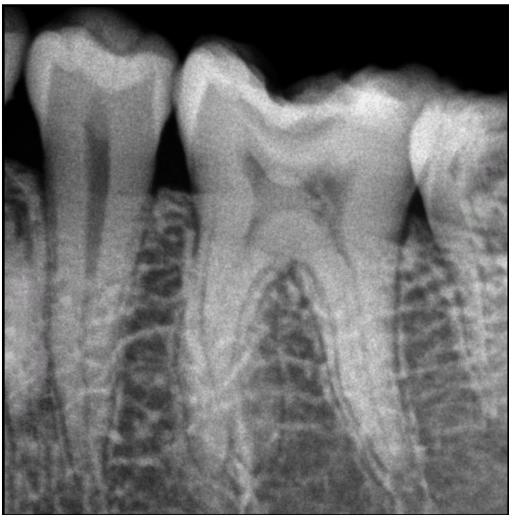

CAVITY PREP



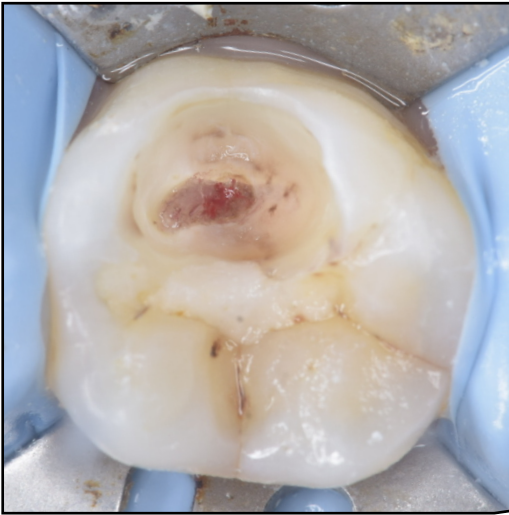

MTA PLACEMENT



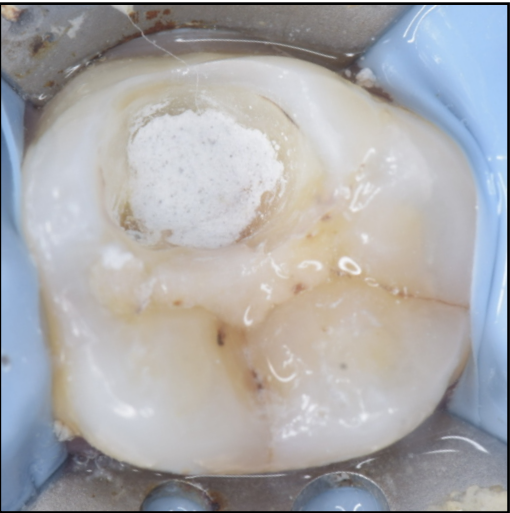

RMGIC PLACEMENT



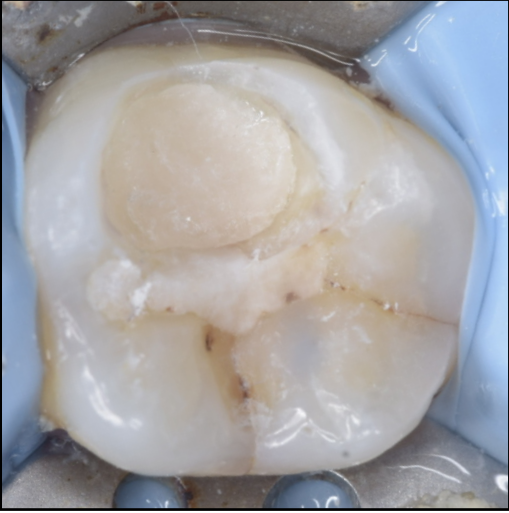

ETCHING



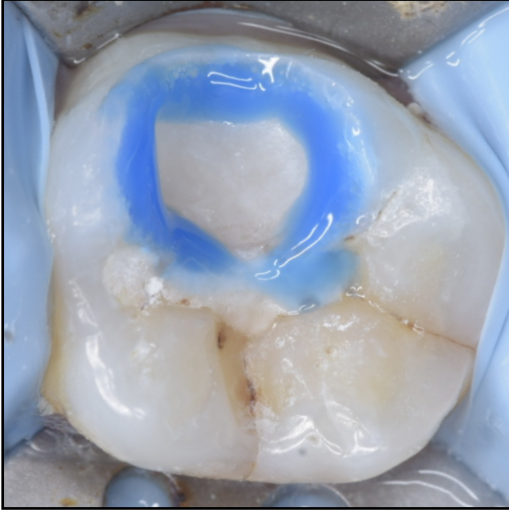

BONDING



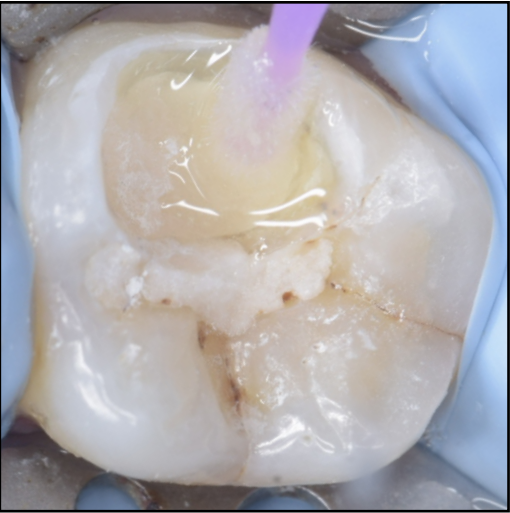

POST OPERATIVE X-RAY



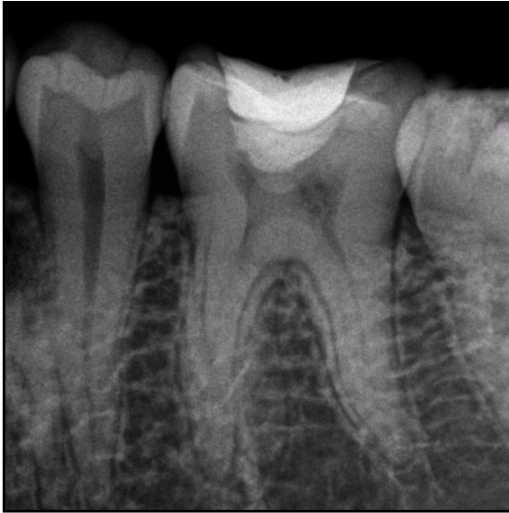

POST- OPERATIVE



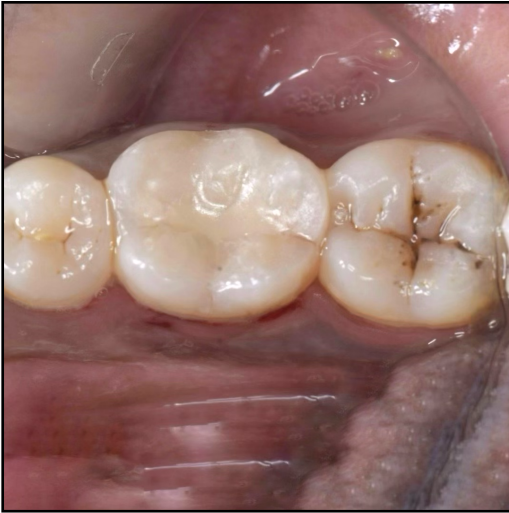

COMMENTS:	STAFF SIGN:
-----------	-------------