

PERFORATION REPAIR CASE SUMMARY: 241119381285

Patient Ms. Bharathipriya reported with pain irt 46. On radiographic examination, inadequate obturation with perforation was noted art 46. GP retrieval was done and perforation site repair was done using MTA. Obturation was followed by an all metal crown.

PATIENT WITH CLINICIAN



OCCLUSAL MAXILLA



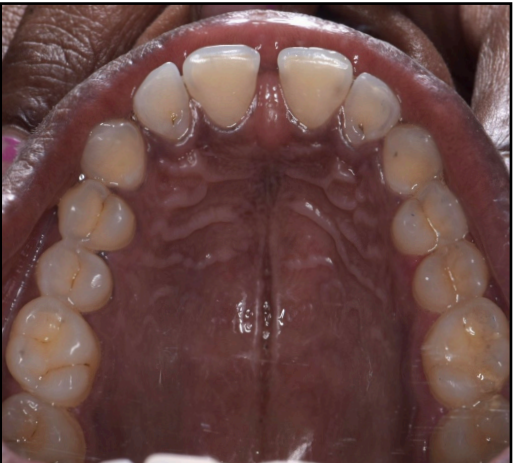

OCCLUSAL MANDIBLE



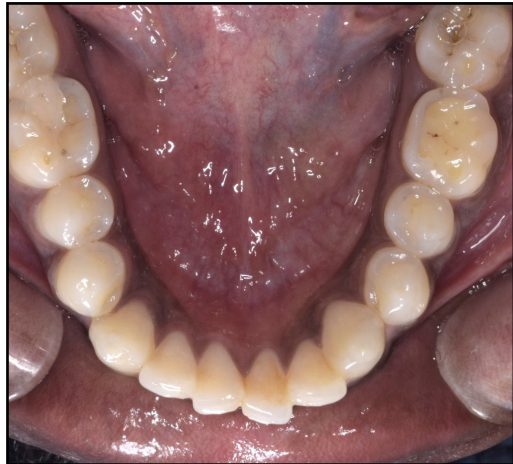

INTRAORAL FRONTAL



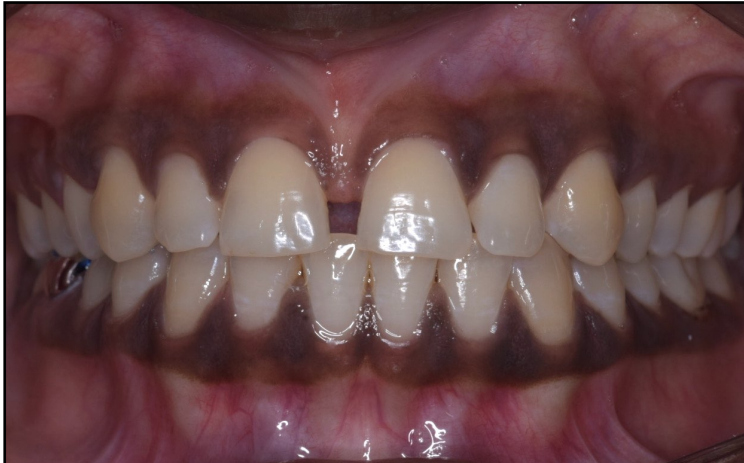

INTRAORAL RIGHT SIDE



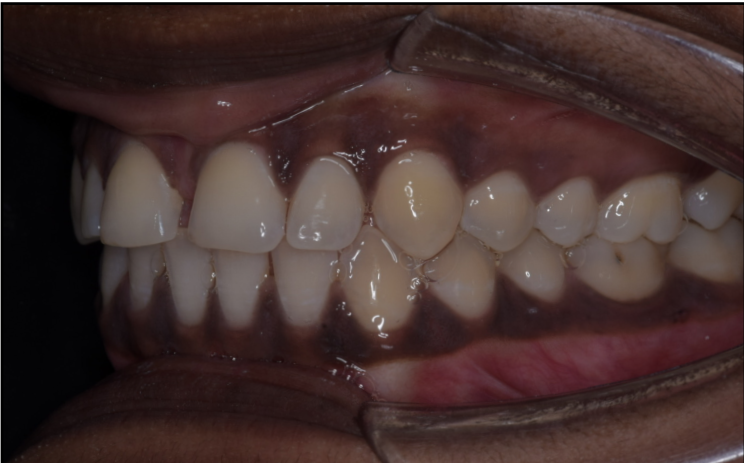

INTRAORAL LEFT SIDE



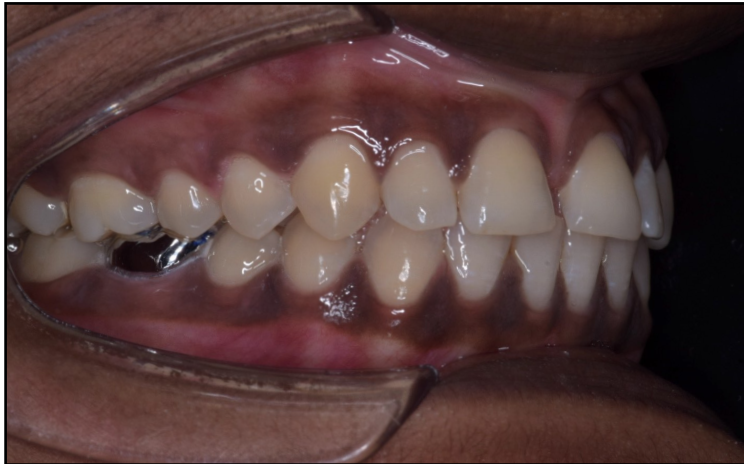

PRE-OPERATIVE



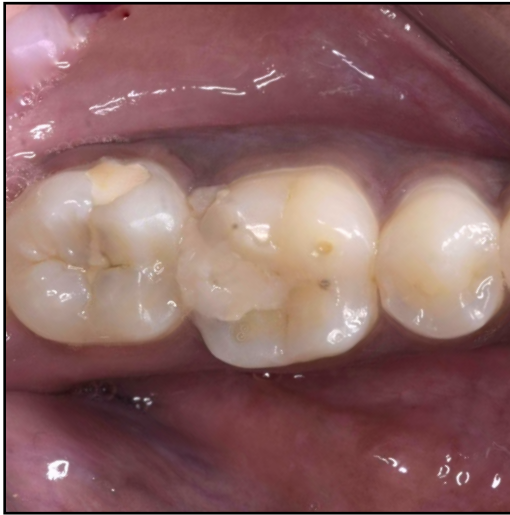

PREOPERATIVE X- RAY



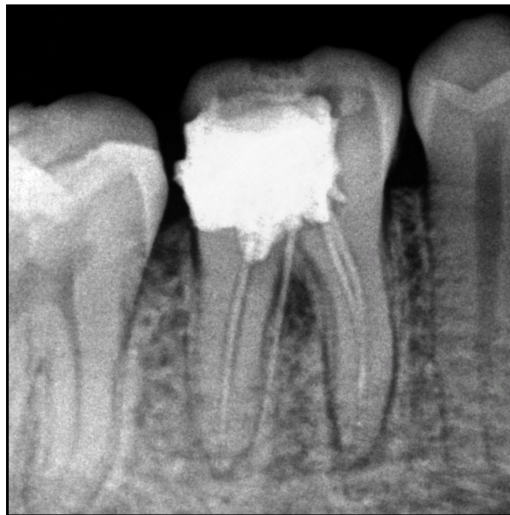

ACCESS CAVITY



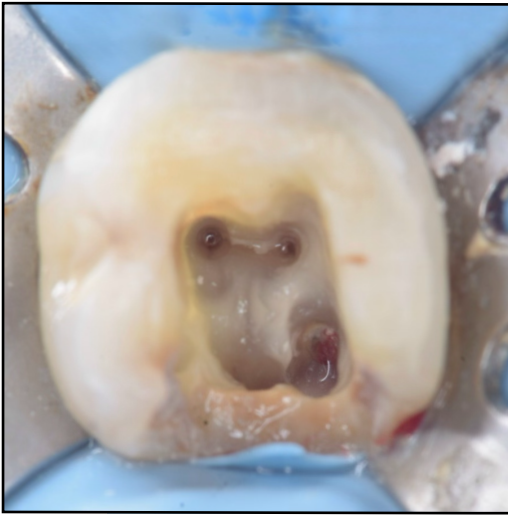

PERFORATION REPAIR



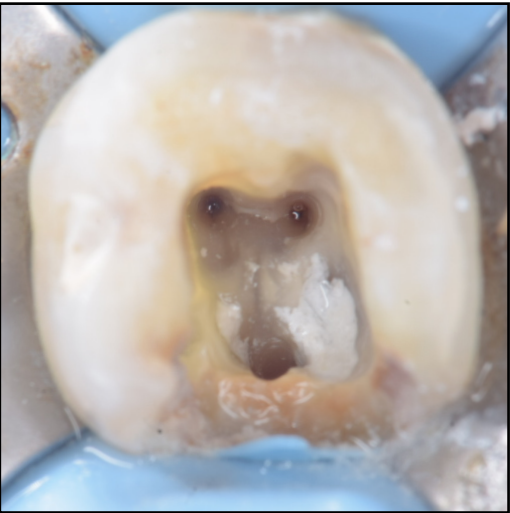

MASTER CONE



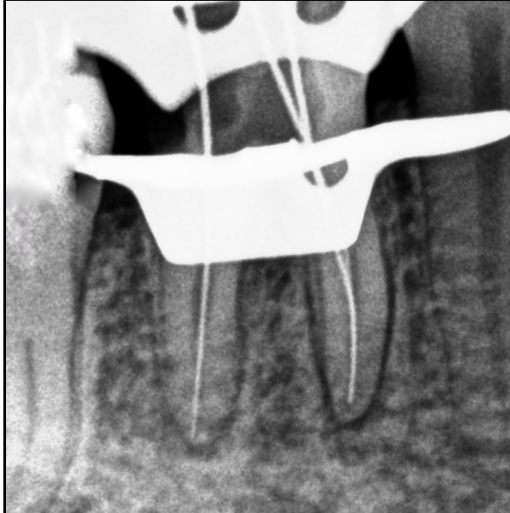

OBTURATION



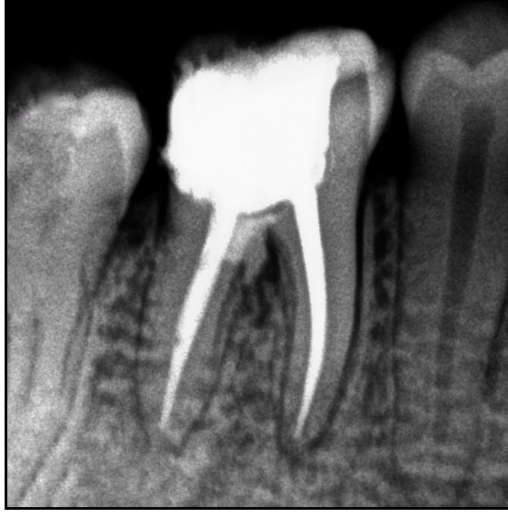

CROWN PREP



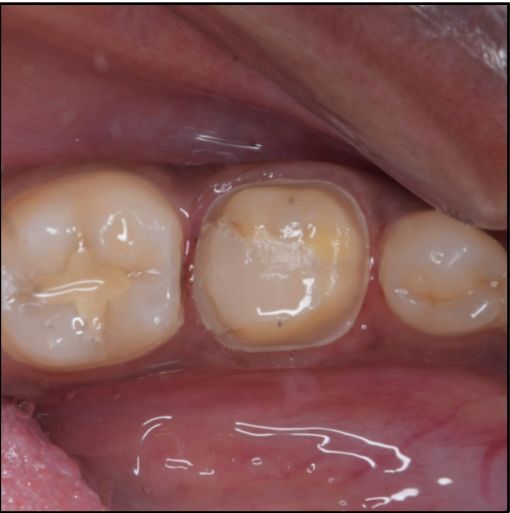

POST OPERATIVE



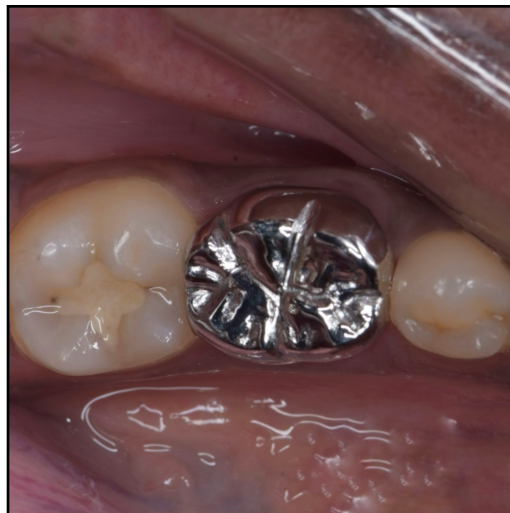

POST- OPERATIVE X-RAY



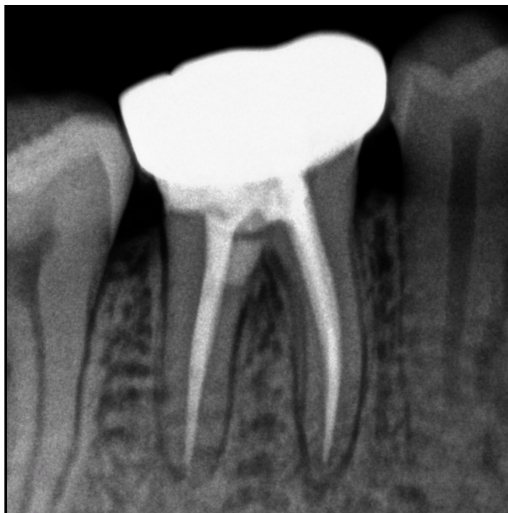

COMMENTS:

STAFF SIGN: