

RE-RCT CASE SUMMARY:230907281944

Patient Ms. Shikha reported with pain in relation to 46. Radiographic evaluation revealed inadequately negotiated and obturated canals, necessitating endodontic retreatment. During retreatment, the distal canal exhibited a sharp apical curvature, which was carefully negotiated and prepared. Thorough cleaning, shaping, disinfection, and final obturation were subsequently completed.

PATIENT WITH CLINICIAN



OCCLUSAL MAXILLA



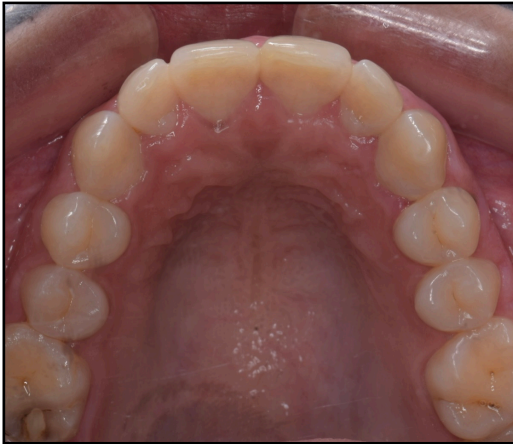

OCCLUSAL MANDIBLE



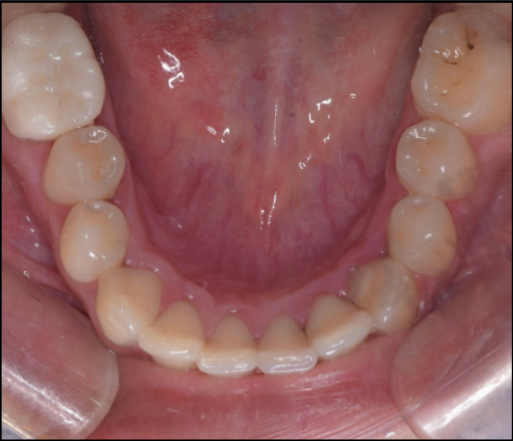

INTRAORAL FRONTAL



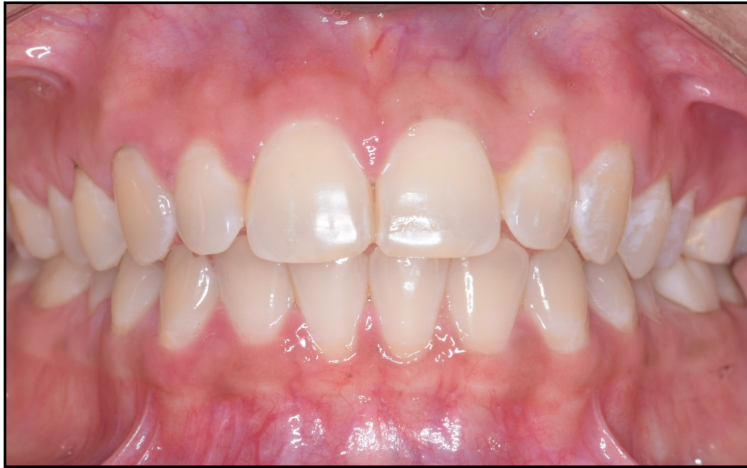

INTRAORAL RIGHT SIDE



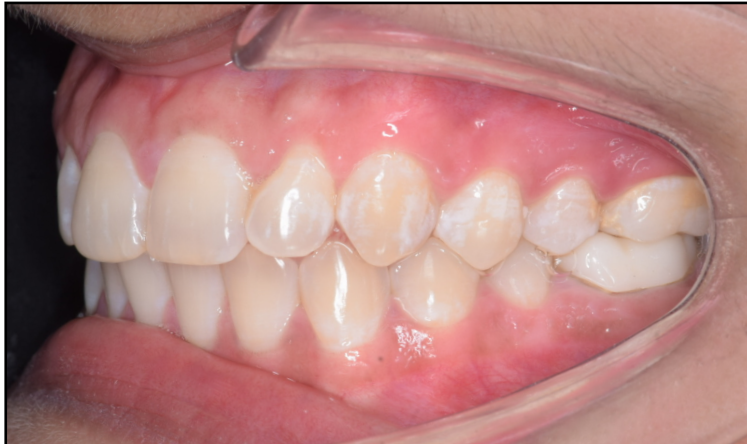

INTRAORAL LEFT SIDE



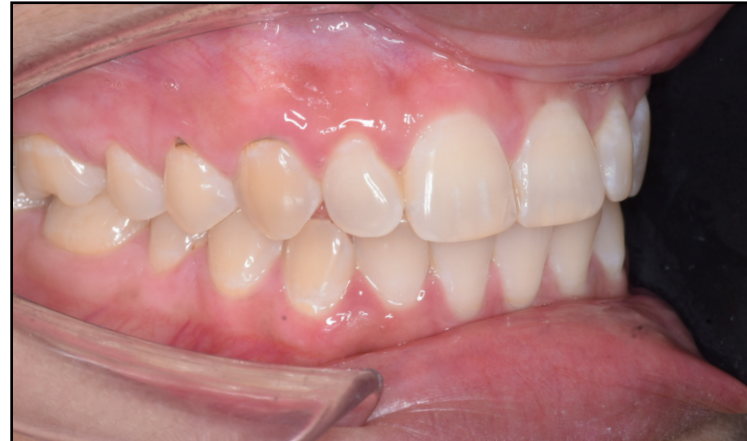

PRE-OPERATIVE



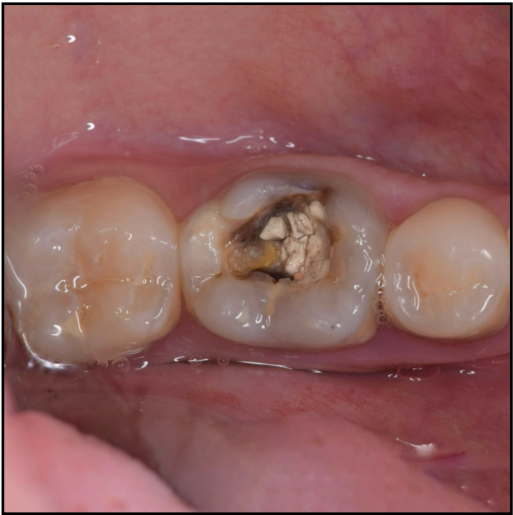

PREOPERATIVE X- RAY



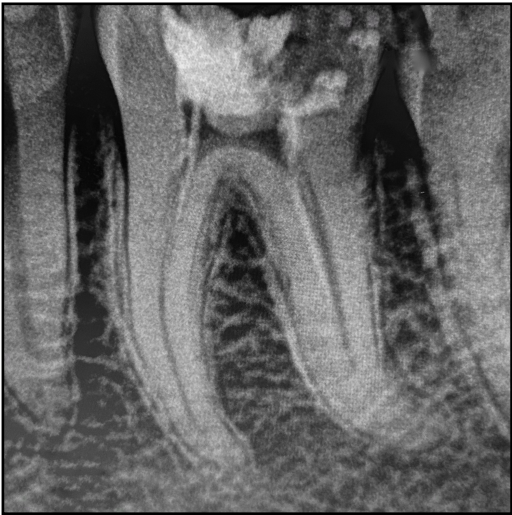

ACCESS CAVITY



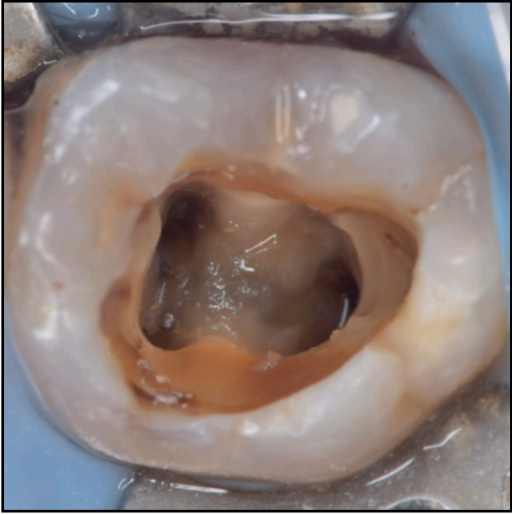

WORKING LENGTH



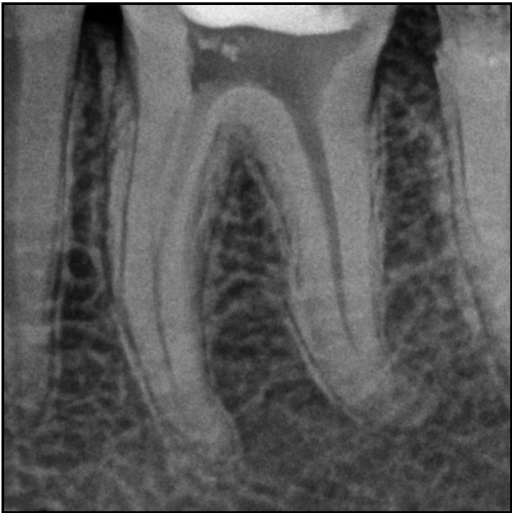

MASTER CONE



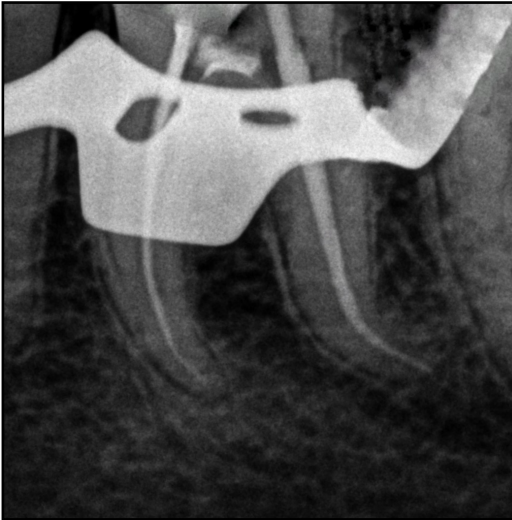

OBTURATION



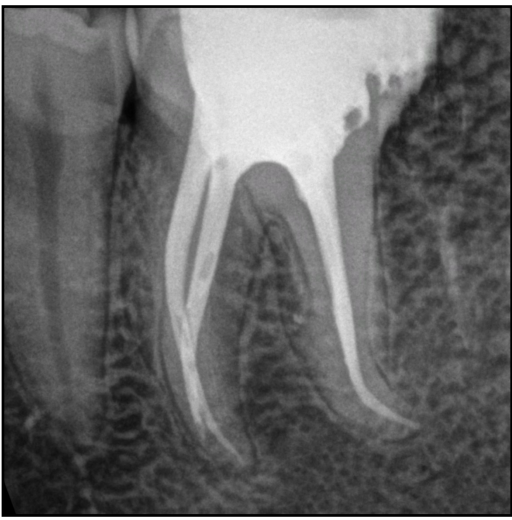

CROWN PREP



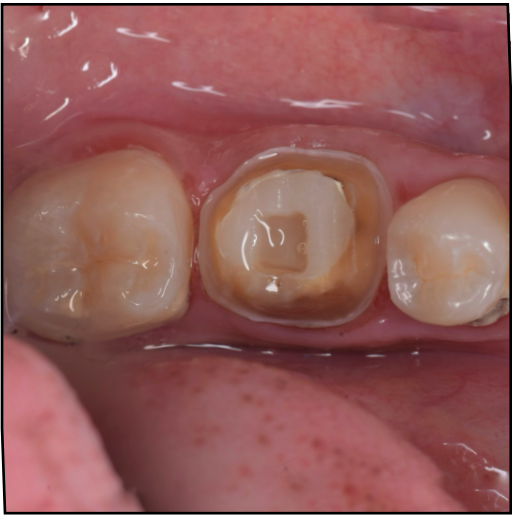

POST OPERATIVE



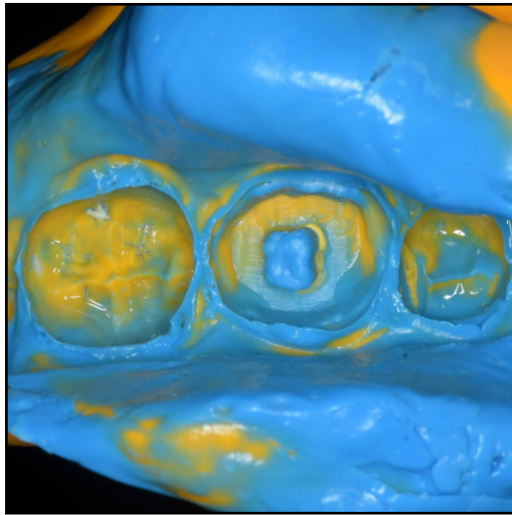

POST- OPERATIVE X-RAY



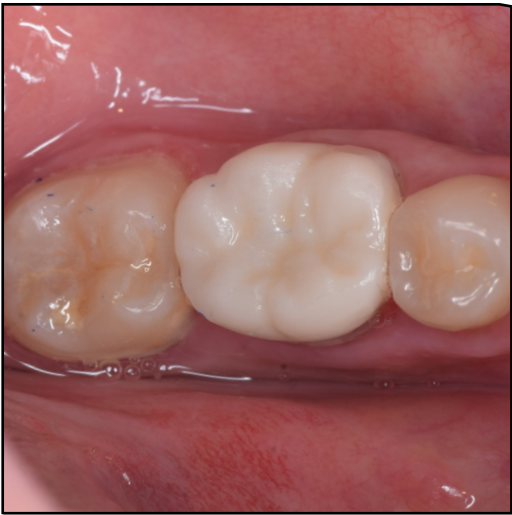

COMMENTS:	STAFF SIGN:
-----------	-------------